Case report EAJNS 4(1): 57-62

Coexistence of Pituitary Macroadenoma and Dacryoadenitis: A Complex Presentation in a Patient.

Authors: Alliyy Loo¹, Michael Magoha¹, Julius Kiboi¹, Emmanuel Nyenze², Callen Onyambu³, Alfred Odhiambo³, Fadhila Yusuf, Mohamed Omar¹

Affiliations:

1. Neurosurgery unit, Department of Surgery, University of Nairobi - Kenya

2. Department of Ophthalmology, University of Nairobi - Kenya

3. Department of Diagnostic Imaging & Radiation Medicine, University of Nairobi - Kenya

Corresponding author: Alliyy Loo. Email: dr.alliyyloo@yahoo.com Received: 26-03-2024; Revised: 07-04-2025; Accepted: 14-01-2025;

DOI: https://dx.doi.org/10.4314/eajns.v4i1.7

Abstract

Pituitary adenomas are slow-growing, benign tumors of the anterior pituitary gland. While their small size usually makes their presence unknown, macroadenomas may cause clinical symptoms due to their mass effect. Dacryoadenitis is inflammation of the lacrimal gland, usually associated with infection. This case report details the clinical assessment and diagnostic journey of a 57-year-old male farmer, J.M., presenting with a constellation of symptoms including bilateral visual deterioration, persistent headaches, and left eye protrusion. Clinical examinations, imaging studies, and histological findings culminated in the identification of a coexisting pituitary macroadenoma and dacryoadenitis. This report highlights the challenges in diagnosing and managing such intricate presentations and emphasizes the necessity of interdisciplinary collaboration for accurate diagnosis and tailored treatment plans. Advancements in minimally invasive surgical techniques and targeted medical therapies have significantly improved patient outcomes and reduced treatment-related morbidity. Future practice should focus on early recognition and effective management of these complex presentations to enhance patient quality of life.

Keywords: Pituitary Macroadenoma, Dacryoadenitis, Bitemporal Hemianopsia

INTRODUCTION

Pituitary adenomas are common intracranial neoplasms that are slow-growing and benign. They are classified based on their size and histology. Pituitary adenomas larger than 10 millimetres (mm) are considered macroadenomas, while those

smaller than 10 mm are classified as microadenomas (1). They usually go unnoticed, mostly being discovered on routine intracranial imaging (2). However, macroadenomas may present with symptoms such as visual impairment and

headaches due to their mass effect. While they can occur at any age, a peak incidence is observed in middle-aged adults. Gender differences exist, with a slight predilection for females. Genetic predisposition and environmental factors may contribute to the development of macroadenomas. warranting further investigation (3).Histologically. macroadenomas exhibit cellular heterogeneity. their reflecting diverse hormonal activity. The most common subtypes include somatotroph, lactotroph, corticotroph, and gonadotroph adenomas.

Dacryoadenitis is inflammation of the lacrimal gland. It may arise from infectious, autoimmune, or idiopathic causes (4).

Histologically, dacryoadenitis presents a spectrum of findings, ranging from lymphocytic infiltrates to granulomatous inflammation. Immunohistochemical analyses are pivotal for identifying specific etiologies, including viral, bacterial, or autoimmune origins. Complications dacryoadenitis extend beyond local inflammation. encompassing visual disturbances. and systemic proptosis. seguelae in severe cases. Chronic or recurrent inflammation may lead to fibrosis. posing a risk for functional impairment. We report a case of a 57-year-old male who presented with visual impairment, persistent headaches, and left eye protrusion for four months.

CASE PRESENTATION

J.M., a 57-year-old male farmer, sought medical attention due to a progressive decline in vision bilaterally over four months, concurrent with persistent headaches and left eve protrusion of similar duration. The evolution of symptoms and associated clinical findings prompted a comprehensive investigation into potential underlying etiologies. The patient presented with gradual visual decline leading to functional impairment, described as bumping into objects on the sides during activities. Persistent frontal headaches, relieved by over-the-counter analgesics, and left eye painless and protrusion. gradually increasing in size, were noted without associated trauma or typical migraine symptoms. Examination revealed reduced visual acuity, bitemporal hemianopsia, left

eye proptosis, and ophthalmoparesis (Table 1). Imaging studies, including CT and MRI scans, identified isodense masses at the sella turcica and left lacrimal gland, extending intracranially and into the orbit without bony erosions (Figures 1 and 2).

Diagnosis

The differential diagnoses encompassed macroadenoma, optic chiasm pituitary glioma, lacrimal gland tumor. hemangioblastoma, or lymphoma. Biopsy results elucidated dacryoadenitis and pituitary adenoma, culminating in the coexisting diagnosis of pituitary macroadenoma and dacryoadenitis.

Table 1: Ocular examination findings.

	Right Eye	Left eye
Visual acuity	6/9	6/24
Color vision	Normal	Normal
Visual field	x x	X X
Extra-ocular muscle motility	Free	-3 -3 -4 -3 -3
Eye lids and lashes	Normal	Normal
Conjuctiva	Atopic	Atopic
Cornea	Clear	Clear
Anterior chamber	Deep and quiet	Deep and quiet
Iris	Normal	Normal
Pupils	Reactive to light, 3mm	Relative Afferent Pupillary Defect Grade 2+
Lens	Clear	Clear
Fundus	Cup-disc ratio 0.5, normal macula & vessels	Cup-disc ratio 0.5, normal macula and vessels
Proptosis examination	Normal findings	Inferonasal dystopia, 2mm extra- axial, lagophthalmos, resistant to retropulsion, no bruits, with intact orbital rim
Relative exophthalmometry	20 mm	35 mm

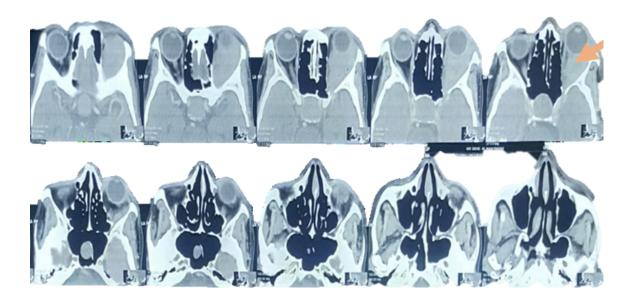

Figure 1: Contrast-enhanced CT Axial scan head, showing a mass in the left orbit (arrow)

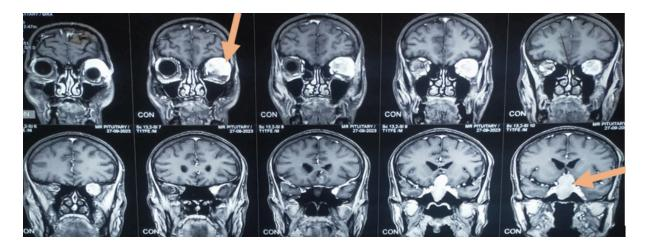

Figure 2: T1-weighted MRI scan with contrast showing a mass in the left orbit and a pituitary mass.

DISCUSSION

The presented case of a 57-year-old male impairment, with visual persistent and left eye protrusion headaches. underscores the complexity and clinical challenges associated with concomitant pituitary macroadenoma and dacryoadenitis. The etiology of visual impairment, headaches, and seizures secondary to a pituitary adenoma is multifaceted, rooted in the anatomical proximity of the pituitary gland to critical neurovascular structures.

Pituitary adenomas, neoplasms arising from the pituitary gland, exert pressure on the optic chiasm as they expand within the sella turcica, leading to visual impairment(5). Compression of the optic nerves results in characteristic visual field deficits, such as bitemporal hemianopia(6). Additionally, the adenoma's mass effect on surrounding structures, including the cavernous sinus and adjacent brain tissues, contributes to headaches, often attributed to increased

intracranial pressure(7). This mass effect also lead to proptosis(8). may neurovascular compression may induce alterations in cerebral blood flow. predisposing individuals to headaches. Furthermore, as the adenoma grows and extends beyond the sella turcica, it can impinge upon surrounding brain regions, potentially triggering seizures through mechanisms that under remain investigation(9). The intricate interplay of anatomical relationships. hormonal dysregulation, and local mass effects underscores the complex etiology of these neurological manifestations in the context of pituitary adenomas.

The concurrent occurrence of pituitary macroadenoma and dacryoadenitis in our patient is an unusual clinical scenario. These two entities are distinct in their anatomical locations and etiological factors. Pituitary adenomas typically arise from the turcica(1), while dacryoadenitis of the inflammation lacrimal involves gland(4). Accurate diagnosis of the dual pathology was achieved through comprehensive imaging studies, including

CT and MRI scans. These modalities revealed isodense masses at the sella turcica and left lacrimal gland, highlighting the importance of multimodal diagnostic approaches in complex cases. Histological evaluation, including immunohistochemical confirmed the macroadenoma's diverse hormonal activity and identified the specific etiology of dacryoadenitis possibly by direct extension and compression, obstruction of tear drainage or indirect effects through inflammation or infection. The clinical implications of this case extend beyond the simultaneous pituitary macroadenoma and dacryoadenitis. The patient's visual impairment, bitemporal hemianopsia, left eye proptosis, ophthalmoparesis underscore the potential complications associated with these conditions. The risk of chronic inflammation leading to fibrosis in dacryoadenitis and the mass effect of pituitary adenomas both functional impairment. contribute to emphasizing the importance of timely diagnosis and intervention(10).

Conclusion:

J.M.'s case delineates the challenges encountered in diagnosing the coexistence of macroadenoma pituitary and dacrvoadenitis and highlights significance of interdisciplinary collaboration for accurate diagnosis and individualized treatment regimens. This report contributes knowledge the expanding to concerning complex orbital pathologies, advocating for comprehensive evaluations and collaborative care in similar clinical management scenarios. The Ωf multidisciplinary, macroadenomas is involving endocrinologists, neurosurgeons, and radiation oncologists. Treatment modalities include surgery, medical therapy, and radiation therapy, often employed in combination based on tumor characteristics and patient-specific factors.The multidisciplinary approach led to successful

management of J.M.'s condition, with a favorable prognosis due to timely intervention and advanced treatment modalities.

Advancements in minimally invasive surgical techniques and targeted medical therapies have improved outcomes and reduced treatment-related morbidity. The convergence of symptoms and diagnostic findings underscored the complexity of these coexisting conditions, necessitating a multidisciplinary approach involving ophthalmologists. neurologists. and oncologists. practice Future should emphasize the importance of recognizing and managing such complex presentations to improve patient outcomes and quality of

REFERENCES

- Russ S, Anastasopoulou C, Shafiq I. Pituitary Adenoma. In: StatPearls [Internet]. Treasure Island (FL): StatPearls Publishing; 2023 [cited 2023 Dec 10]. Available from: http://www.ncbi.nlm.nih.gov/books/NBK5
- Molitch ME. Diagnosis and Treatment of Pituitary Adenomas: A Review. JAMA. 2017 Feb 7;317(5):516–24.
- Araujo-Castro M, Berrocal VR, Pascual-Corrales E. Pituitary tumors: epidemiology and clinical presentation spectrum. Hormones (Athens). 2020 Jun;19(2):145–55.
- Patel R, Patel BC. Dacryoadenitis. In: StatPearls [Internet]. Treasure Island (FL): StatPearls Publishing; 2023 [cited 2023 Dec 10]. Available from: http://www.ncbi.nlm.nih.gov/books/NBK5 35384/
- 5. Ho RW, Huang HM, Ho JT. The influence of pituitary adenoma size on vision and visual outcomes after trans-sphenoidal adenectomy: a report of 78 cases. Journal of the Chinese Medical Association. 2013 Oct 1;76(10):566-71.

- Jefferson G. Extrasellar extensions of pituitary adenomas. Proceedings of the Royal Society of Medicine. 1957 Jan;50(1):17.
- Moradi Tabriz H, Mollahoseini R, Sadramely MR, Khodadadi K, Sabet MS, Sharifi G, Rahimi-Movaghar V. Visual outcome after surgery in patients with pituitary adenoma: A 15-year survey. Iranian Journal of Neurosurgery. 2018 Jan 1;4(1):23-7.
- 8. Briet C, Salenave S, Chanson P. Pituitary apoplexy. Endocrinology and Metabolism Clinics. 2015 Mar 1;44(1):199-209.
- Raverot G, Vasiljevic A, Jouanneau E, Trouillas J. A comprehensive review of features of somatoproliferative tumor cells. Clinical Endocrinology. 2008;69(4):609-17.
- Olson MC, Hizel LP, Allen CM, Swanson JW, Gilmore JL. Successful Treatment of a Recurrent Lacrimal Gland Mass Using Radiotherapy. Mayo Clinic Proceedings. 2001 Feb 1;76(2):205-9.